

Histological Effects of NightLase® in the Soft Palate of Rats: A Pilot Study

Tugba Unver¹, Aslihan Usumez^{2*}, Emre Aytugur¹, Tugce Kiran³

¹Department of Oral and Maxillofacial Radiology, Faculty of Dentistry, Bezmialem Vakif University, Istanbul, Turkey

²Department of Prosthodontics, Faculty of Dentistry, Bezmialem Vakif University, Istanbul, Turkey

³Department of Pathology, Faculty of Medicine, Bezmialem Vakif University, Istanbul, Turkey

*Corresponding author: Prof. Dr. Aslihan Usumez, Department of Prosthodontics, Faculty of Dentistry, Bezmialem Vakif University, Istanbul, Turkey (Tel: +90 212 453 17 00; Fax: +90 212 621 75 78; e-mail: ash_u@hotmail.com)

ABSTRACT

Objective: The aim of this study is to assess the effects of laser irradiation with a novel snoring handpiece on the histological structures of the soft palate in a rat model.

Background: Snoring is a common problem in adults that affects between 20–50% of the population. The sound of snoring is usually a consequence of the vibration of pharyngeal soft tissue, and treatment aims to reduce these vibrations. There are many types of surgical treatment procedures that have been defined up until now, and among the treatment options, the main goal is to find a simple, safe and effective method.

Methods: Twenty adult Wistar albino rats weighing 200 to 250 g were used in this study. Rats were randomized into two groups as an experimental (n=10) and a control group (n=10). Laser energy was delivered in a horizontal direction to the surface of the soft palate of each rat in the experimental group for 2 minutes with an Er:YAG laser (LightWalker AT, Fotona, Slovenia) with a snoring handpiece (PS04) in non-contact mode (1.15 W, 2 Hz, 1.57 J/cm², SMOOTH mode). The animals were sacrificed after 24 hours, 1 week, 3 weeks or 5 weeks, and the soft palates of each rat were removed by excisional biopsy. The specimens underwent histological examination; contractions were reported as grading from 1+ to 3+. Statistical analysis was performed with Mann-Whitney U-test and Spearman's rho.

Result: A noticeable contraction of the soft palate occurred immediately after laser application.

Conclusion: The present study indicates that Er:YAG laser irradiation with a snoring handpiece (PS04) causes acute shrinkage of the mucosa. This contraction decreases gradually but is still present at the end of the fifth week.

Key words: NightLase, Er:YAG laser, snoring, sleep apnea

Article: J. LA&HA, Vol. 2015, OnlineFirst.

Received: November 5, 2015; Accepted: November 29, 2015

© Laser and Health Academy. All rights reserved.

Printed in Europe. www.laserandhealth.com

I. INTRODUCTION

Snoring is a common problem in adults that affects between 20–50% of the population [1-3]. Although there is no exact definition of snoring, the term indicates a breathing sound that arises during nighttime or daytime sleep [4]. The sound of snoring is usually a consequence of the vibration of pharyngeal soft tissue (most commonly soft palate), so treatment focuses on reducing these vibrations [4, 5].

There are many types of surgical treatment procedures that have been defined up to now [5-9]. Besides these surgical treatments, some nonsurgical procedures are available [10, 11]. Among the treatment options, the main goal is to find a simple, safe and effective procedure that benefits a speedy recovery and return to normal daily life.

In the past, Nd:YAG laser irradiation was used for stiffening the soft palate using a low energy method as a less invasive alternative. Nd:YAG laser stiffening of the soft palate was reported to be simple, safe and effective for reducing the length of the soft palate in the canine model [3]. Recently a new laser irradiation tool was introduced in the market known as NightLase®, which claims to be a non-invasive and effective method for the treatment of snoring and sleep apnea. This treatment is reported to be a fast, safe and efficient method for decreasing the amplitude of snoring through the use of superficial Er:YAG laser light [10]. However, there is no information in the literature about the histological effects of this treatment model on living tissues. Therefore, this study aims to assess the effects of Er:YAG laser irradiation on the histological structures of the soft palate in rat models.

II. MATERIALS AND METHODS

Twenty adult female Wistar albino rats weighing 200 to 250 g were used in this study. Rats were randomized into two groups as an experimental (n=10) and a control group (n=10) following the approval of an animal use protocol by the Bezmialem Vakif University Animal Care Committee.

The rats were anesthetized and Er:YAG laser energy (LightWalker AT, Fotona, Slovenia) was delivered with a snoring handpiece (PS04, LightWalker AT, Fotona, Slovenia) in non-contact mode (1.15 W, 2 Hz, 1.57 J/cm², SMOOTH mode) (Figure 1). The surface of the soft palate of each rat in the experimental group was irradiated for 2 minutes. The laser beam was manually guided across the soft palate horizontally. The control group did not receive any treatment (Figure 2).

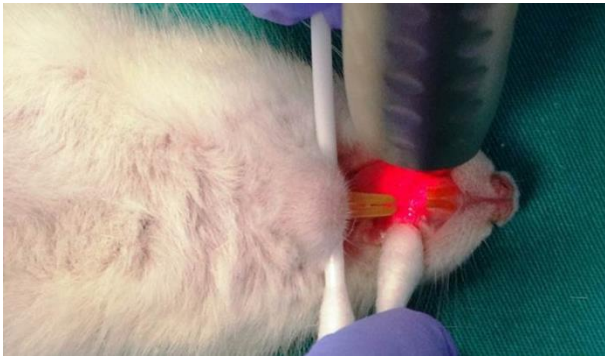

Fig. 1: Application of the PS04 handpiece to the soft palate of the rat

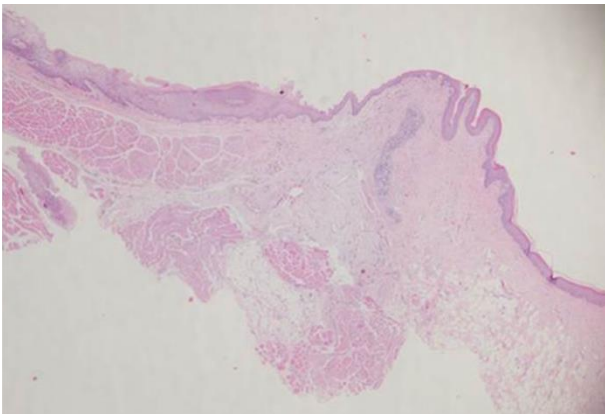

Fig. 2: Normal mucosa of the control group

The animals were sacrificed after 24 hours, 1 week, 3 weeks or 5 weeks. The soft palates of each rat were removed by excisional biopsy. The specimens underwent histological examination with an optical microscope (CX 31, Olympus, Tokyo, Japan) used for the examination (X4 and X10 zoom).

Sections were evaluated by an experienced pathologist without any knowledge of the type of

animal group and inflammation; contraction was reported as grading from 1+ to 3+.

Statistical analysis was done with Statistical Package for Social Sciences (SPSS) for Windows 10.0 and, where appropriate, Mann-Whitney U-test and Spearman's rho, with P values less than 0.05 considered significant.

III. RESULTS

The overlying mucosa of each rat in the experimental group was intact, with some superficial blanching, but carbonization of the tissue was not observed. All animals recovered normally and tolerated normal intake of food and water within 1±1.5 hours after reaction from the anesthesia, without any complications thereafter. There was no exposed wound, bleeding or necrosis to be found when the soft palate was observed macroscopically after sacrificing the animals.

A noticeable contraction of the soft palate occurred immediately after laser application (Figure 3). After the first 24 hours, contraction of the tissue was labeled as level 2.5. Shrinkage decreased gradually and was scored as 1.6 at the first week, 1.3 at the third week, but was still present at the end of fifth week at level 1.

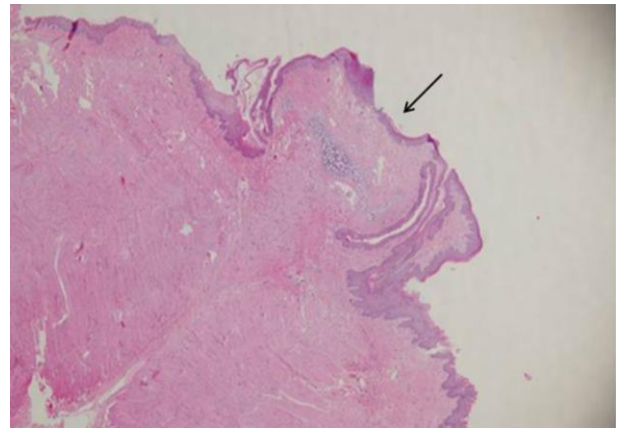

Fig. 3: Acute shrinkage of the soft palate

IV. DISCUSSION

This study evaluated the contraction of the soft palate of rats after Er:YAG laser irradiation. Histologically, acute shrinkage was observed in the experiment (Figure 3). Snoring is a problem that affects the majority of the population. A narrowed pharyngeal airway and extra vibratory tissue are what cause snoring [5], and the general aim of treatment options is to expand the airway and eliminate the redundant vibratory structures. The optimal treatment would effectively decrease the sound of snoring while being simple and safe [4].

Research on surgical approaches of snoring and sleep apnea has focused on causing less tissue damage. Haytaoglu et al. [7] compared the effects of palatal implants and uvulopalatal flaps on snoring and sleep apnea management. They reported that hospitalization, preoperative laboratory studies and loss of labor make uvulopalatal flaps an expensive and non-preferred method for snoring and sleep apnea treatment, while palatal implants could be placed in shorter time under local anesthesia with a lower rate of morbidity.

Wang et al. [3] used Nd:YAG laser as an alternative to uvulopalatopharyngoplasty (UPPP) on an animal model and demonstrated the stiffening and elevation of the soft palate. They reported that Nd:YAG laser seemed to be effective in palate shortening and stiffness of the canine, but it remained to be determined if it would produce the same effects in human subjects.

Traditional surgical and non-surgical treatments do not provide satisfactory consequences, and surgical methods are also associated with some significant risks such as pain, hemorrhage, infection and malfunction [3,4]. Er:YAG laser irradiation, on the other hand, is reported to be a non-invasive and more effective method available for treating snoring and sleep apnea [10,14]. The method uses Er:YAG laser energy, which causes a contraction of the collagen fibers and provides an opening of the airway to decrease snoring and apnea with a 90% success rate. No side effects have been reported after Er:YAG laser irradiation in the treatment of snoring [10]. Similarly, Dovsak et al. [14] showed that Er:YAG laser treatment is a safe method and is easily tolerated by patients.

In this study, mucosal contraction can be seen immediately after laser irradiation as a result of the thermal effect on the tissue. Due to the contraction of the pharyngeal soft tissue, the airway expanded and vibrations of the pharyngeal soft tissue were eliminated. Meanwhile, the mucosa remained intact, with no evidence of bleeding, severe inflammation, carbonization, necrosis or any other complication.

Among the literature, this is the first study to evaluate the contraction of the soft palate from a histological basis after NightLase® application. The limitations of the current study include using a small number of animals because of animal-use protocols, which unfortunately makes it difficult to state predictive value. Another limitation is the need for sacrifice of the rats for histological analysis, which made repetitive application of NightLase® impossible. Future studies with higher numbers of subjects and repetitive laser irradiation are needed to be able to draw more definitive conclusions.

V. CONCLUSIONS

The present study indicates that Er:YAG laser irradiation with a snoring handpiece (PS04) causes acute shrinkage of the mucosa. This contraction decreases gradually but is still present at the end of fifth week. This treatment option may be considered safe due to the absence of any carbonization, necrosis or hemorrhage.

REFERENCES

1. Hsia JC, Camacho M, Capasso R. (2014) Snoring exclusively during nasal breathing: a newly described respiratory pattern during sleep. *Sleep Breath* 18:159–164.
2. Lugaresi E, Cirignotta F, Coccagna G, Baruzzi A. (1982) Snoring and the obstructive apnea syndrome. *Electroencephalogr Clin Neurophysiol. Suppl.* 421–30.
3. Wang Z, Rebeiz EE, Shapshay S. (2002) Laser soft palate “stiffening”: An alternative to uvulopalatopharyngoplasty. *Lasers Surg Med* 30: 40–43.
4. Rotenberg BW, Luu K. (2012) Four-year outcomes of palatal implants for primary snoring treatment: A prospective longitudinal study. *Laryngoscope* 122: 696–699.
5. Chiesa Estomba C, Rivera Schmitz T, Ossa Echeverri CC, Betances Reinoso FA, Fariña Conde J, Alonso Parraga D. (2015) The treatment of snoring by radiofrequency-assisted uvulopalatoplasty and results after one-session protocol: a prospective, longitudinal, non-randomized study. *Eur Arch Oto-Rhino-Laryngology* 272: 3059–3063.
6. Fujita S, Conway W, Zorick F, Roth T. (1981) Surgical correction of anatomic abnormalities in obstructive sleep apnea syndrome: uvulopalatopharyngoplasty. *Otolaryngol Head Neck Surg* 89: 923–34.
7. Haytaoglu S, Kayabasoglu G, Sezen OS. (2014) Comparison of Two Techniques in Simple Snoring and Obstructive Sleep Apnea Syndrome Patients: Palatal Implant or Uvulopalatal Flap. *Eur J Gen Med* 11(3):179-186
8. Blumen MB, Vezina JP, Bequignon E, Chabolle F. (2013) Snoring intensity after a first session of soft palate radiofrequency. *Laryngoscope* 123: 1556–1559.
9. Poyrazoglu E, Dogru S, Saat B, Gungor A, Cekin E, Cincik H. (2006) Histologic effects of injection snoreplasty and radiofrequency in the rat soft palate. *Otolaryngol. - Head Neck Surg* 135: 561–564.
10. Svahnström K. (2013) Er:YAG Laser Treatment of Sleep-Disordered Breathing. *J Laser Heal Acad* 2:13-16.
11. Fiz JA, Prat JM, Jané R. (2009) Treatment of Patients With Simple Snoring. *Arch Bronconeumol (English Ed)* 45: 508–515.
12. Baisch A, Maurer JT, Hörmann K, Stuck BA (2009) Combined radiofrequency assisted uvulopalatoplasty in the treatment of snoring. *Eur Arch Oto-Rhino-Laryngology* 266:125–130.
13. Hultcrantz E, Harder L, Loord H (2010) Long-term effects of radiofrequency ablation of the soft palate on snoring. *Eur Arch Oto-Rhino-Laryngology* 267: 137–142.
14. Dovsak D, Gabrijelcic J, Vizintin Z. (2011) NightLase TM – a New Laser Treatment Method for the Reduction of Snoring and Sleep Apnea – a Pilot Study. 1:9-10.

The intent of this Laser and Health Academy publication is to facilitate an exchange of information on the views, research results, and clinical experiences within the medical laser community. The contents of this publication are the sole responsibility of the authors and may not in any circumstances be regarded as official product information by medical equipment manufacturers. When in doubt, please check with the manufacturers about whether a specific product or application has been approved or cleared to be marketed and sold in your country.